Uterus and Associated Structures



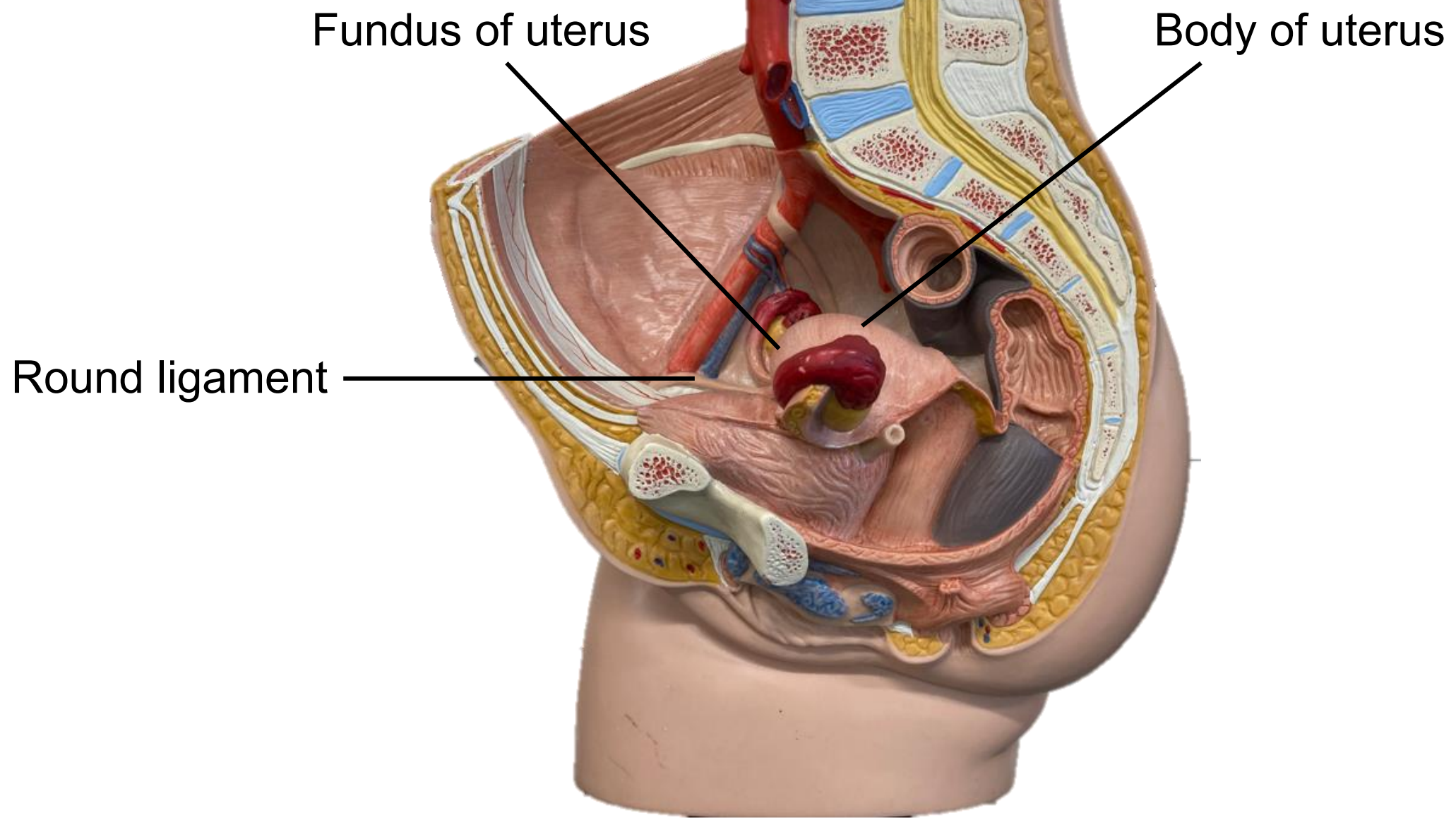

Fundus of uterus

Round ligament

Myometrium

Endometrium

Cervix of uterus

Vagina



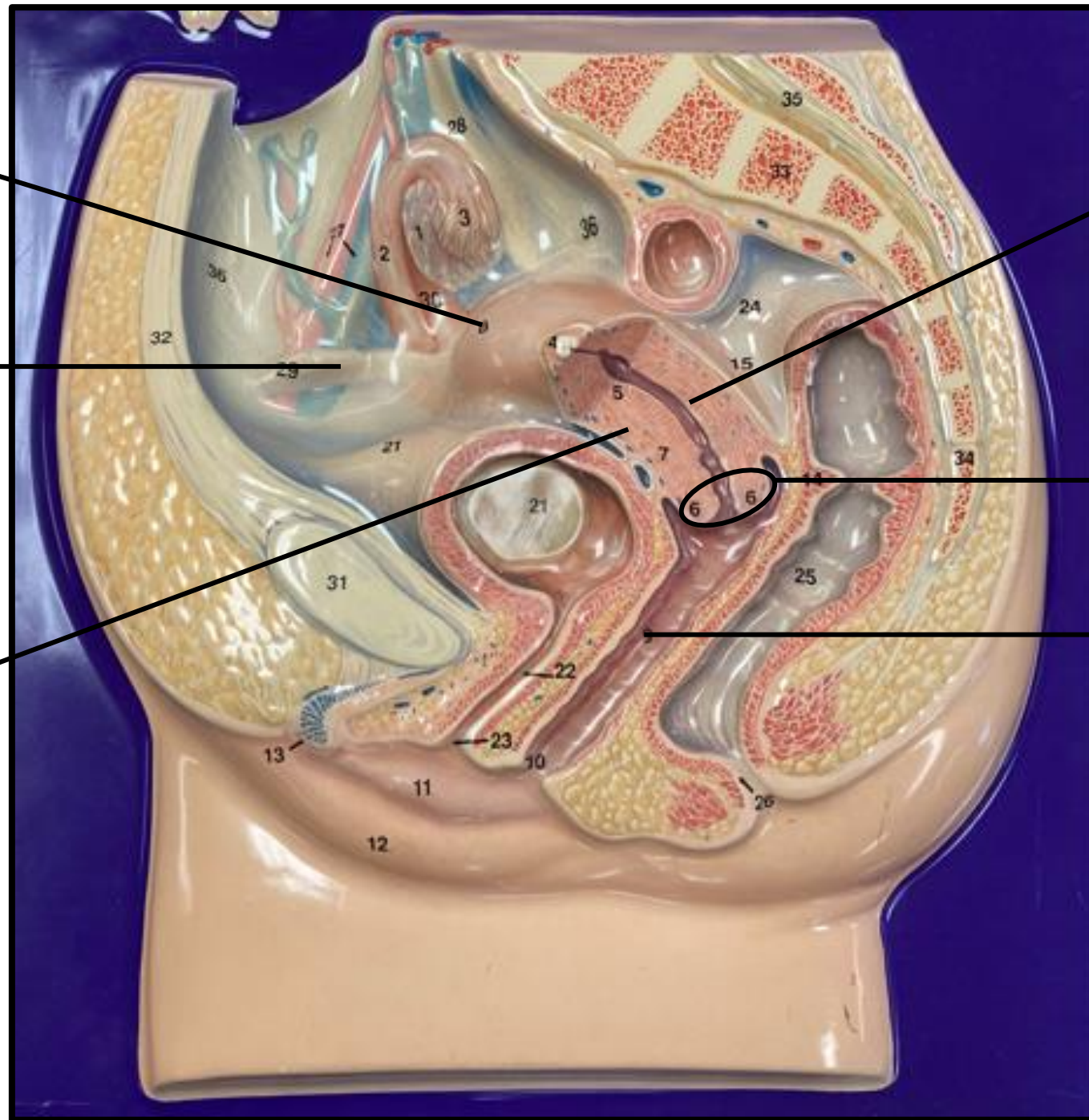

Uterus and Associated Structures

Endometrium



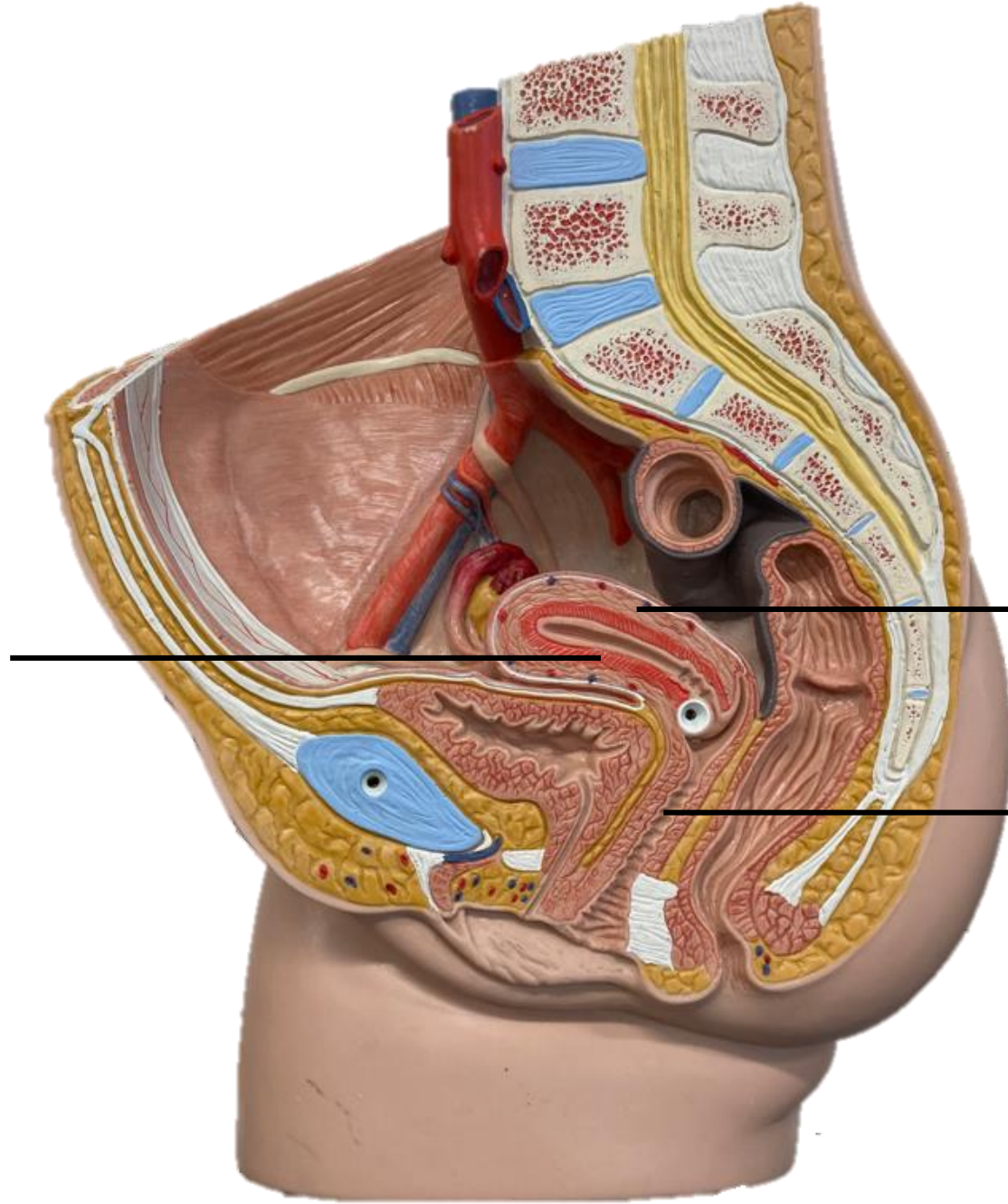

Myometrium

Vagina

Uterus and Associated Structures



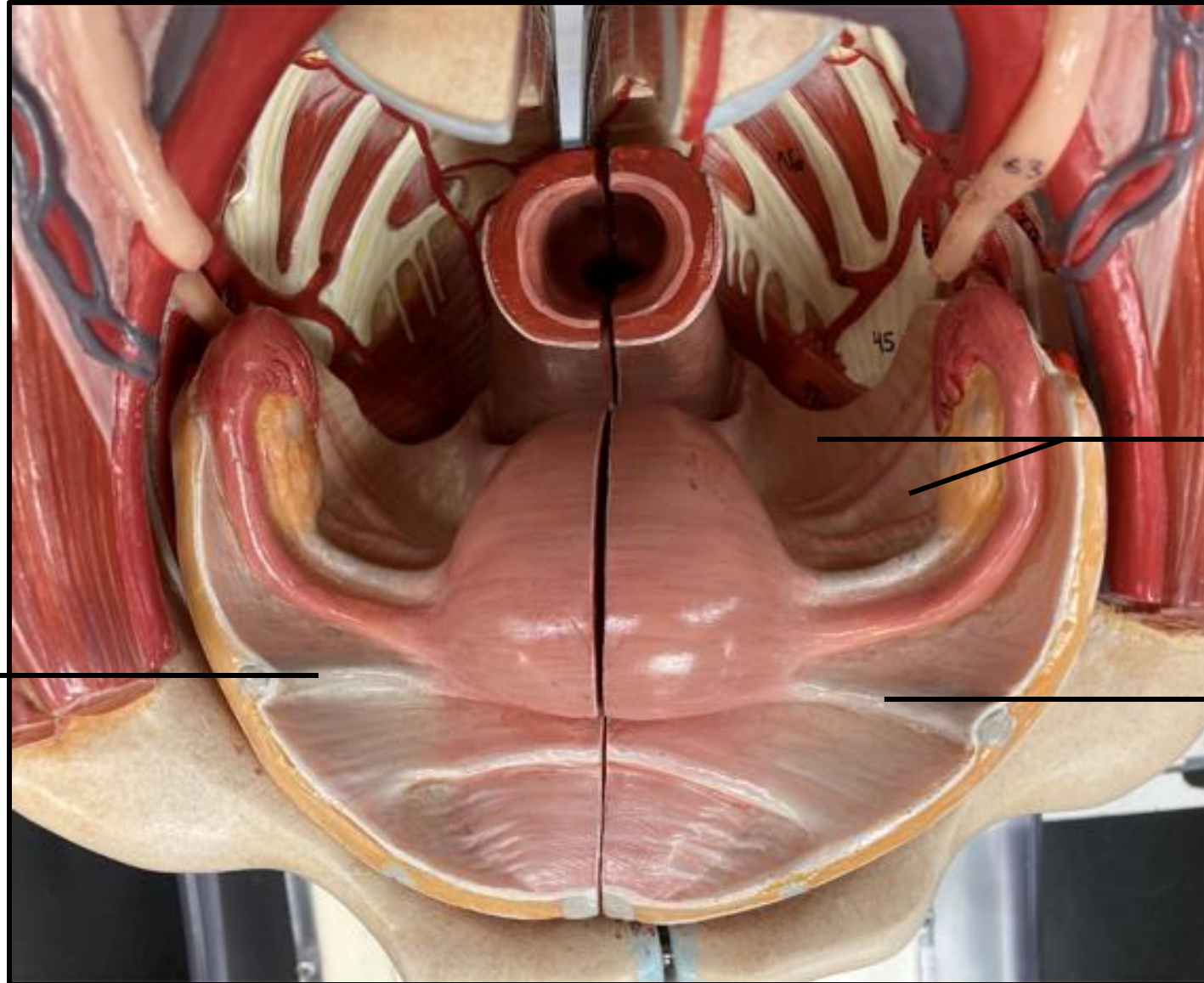

Broad ligament

Round ligament

Round ligament

Uterine tubes and Associated Structures

Ovarian ligament

Ovary



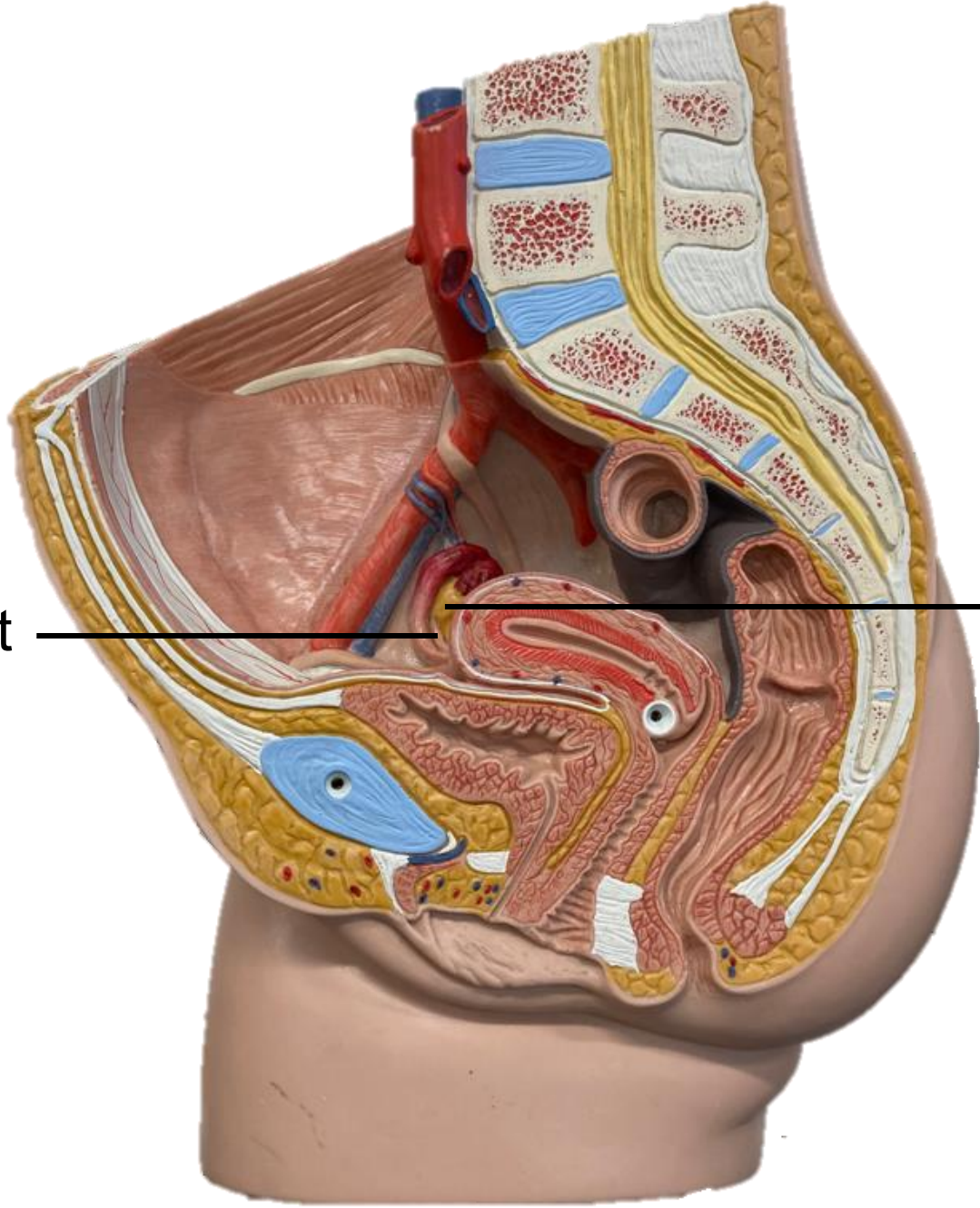

Uterine tubes and Associated Structures

Ovarian ligament

Ovary



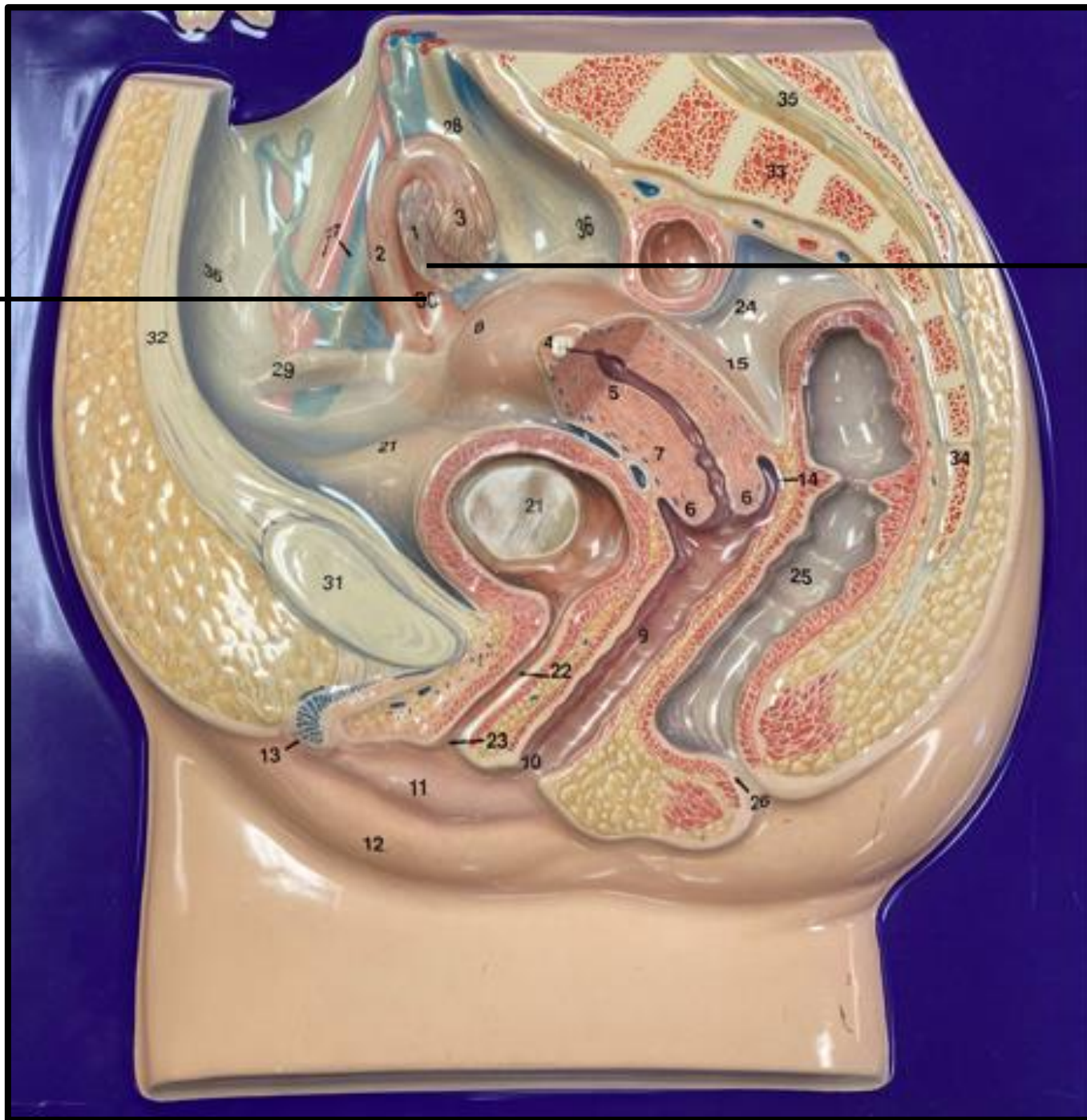

Uterine tubes and Associated Structures



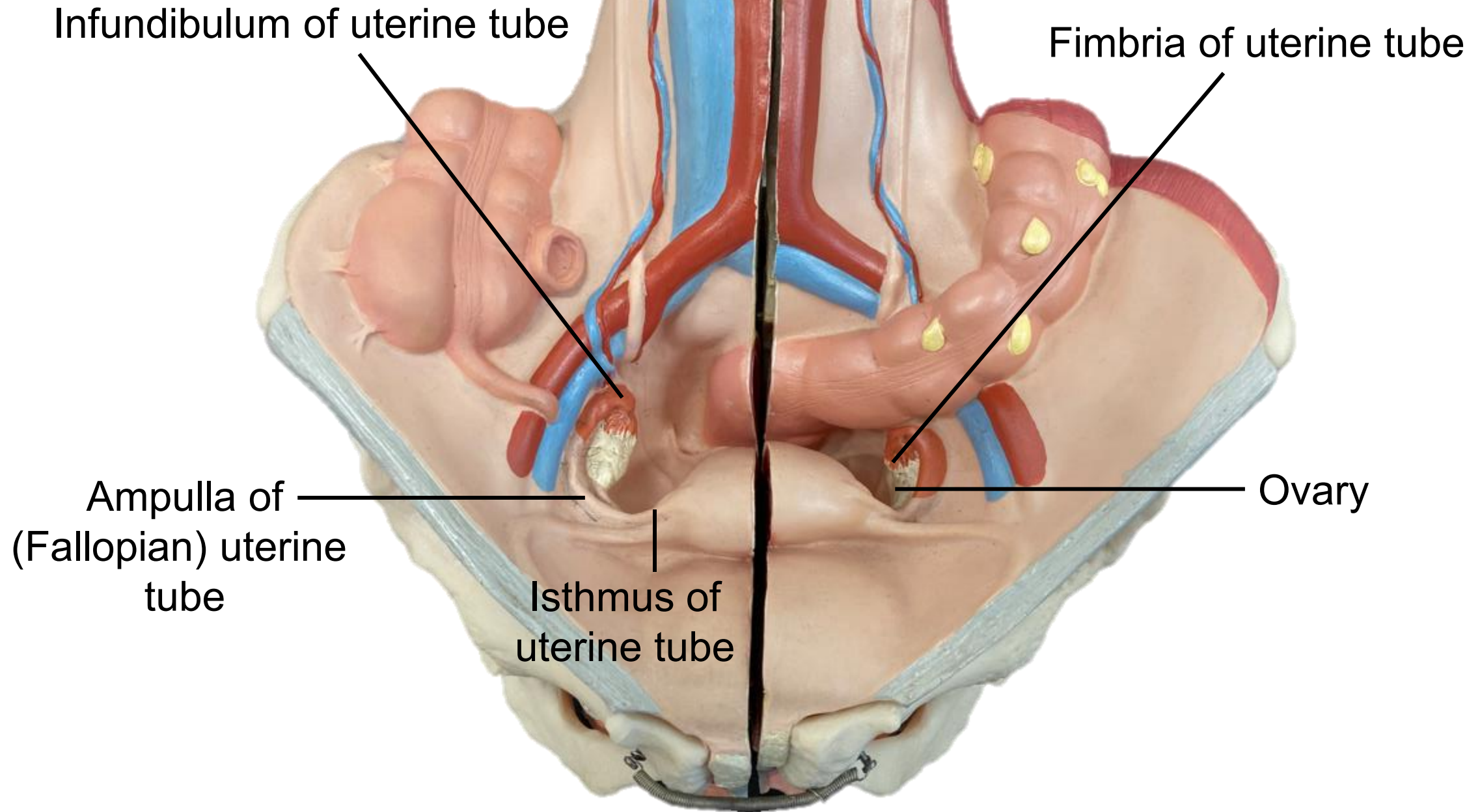

Associated Structures

Clitoris

Urethra

Labium majora

Labium minora



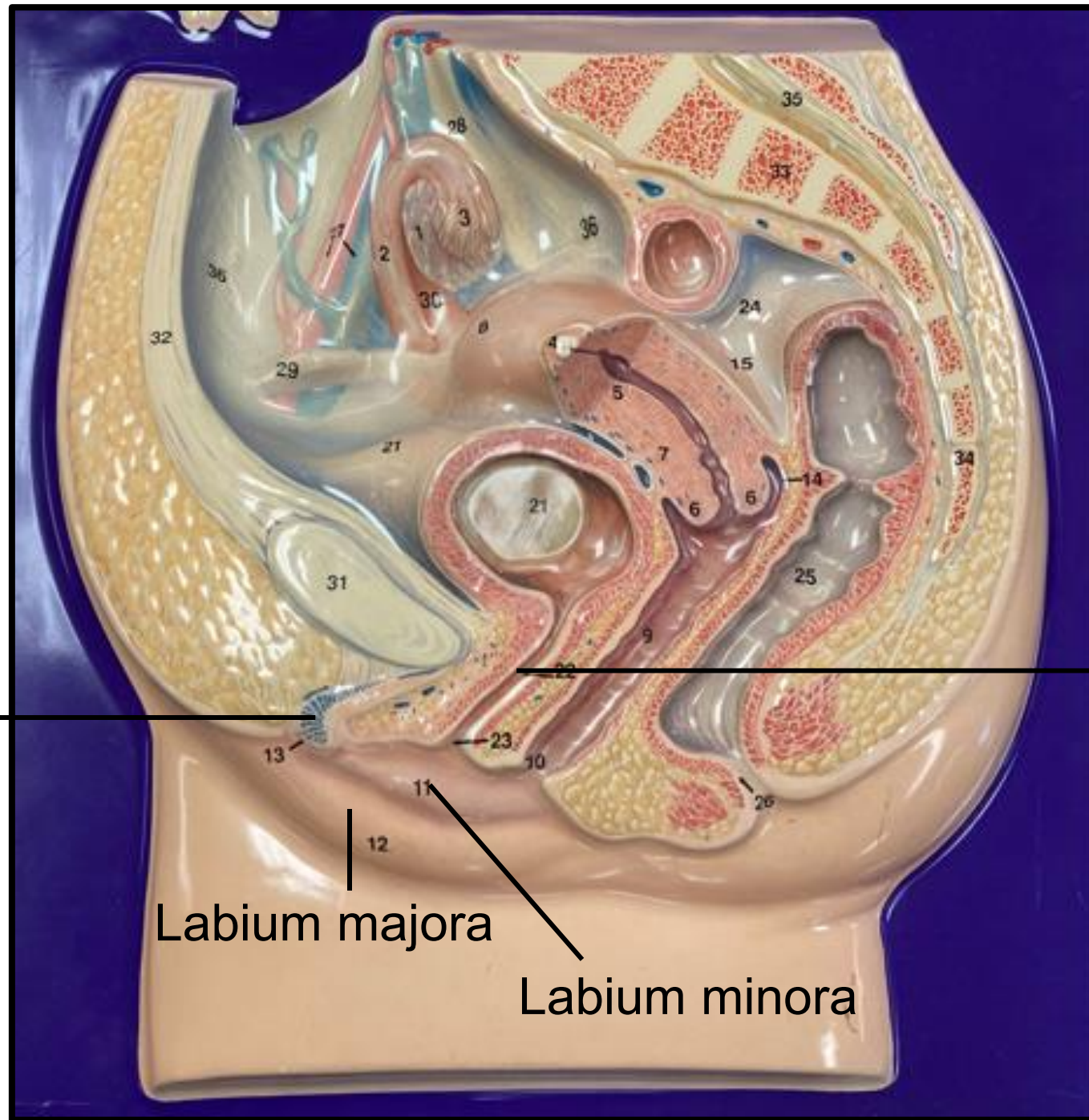

Associated Structures

